- **Figura 1.**

Corte axial em T2 mostrando tumor em células etmoidais à esquerda.



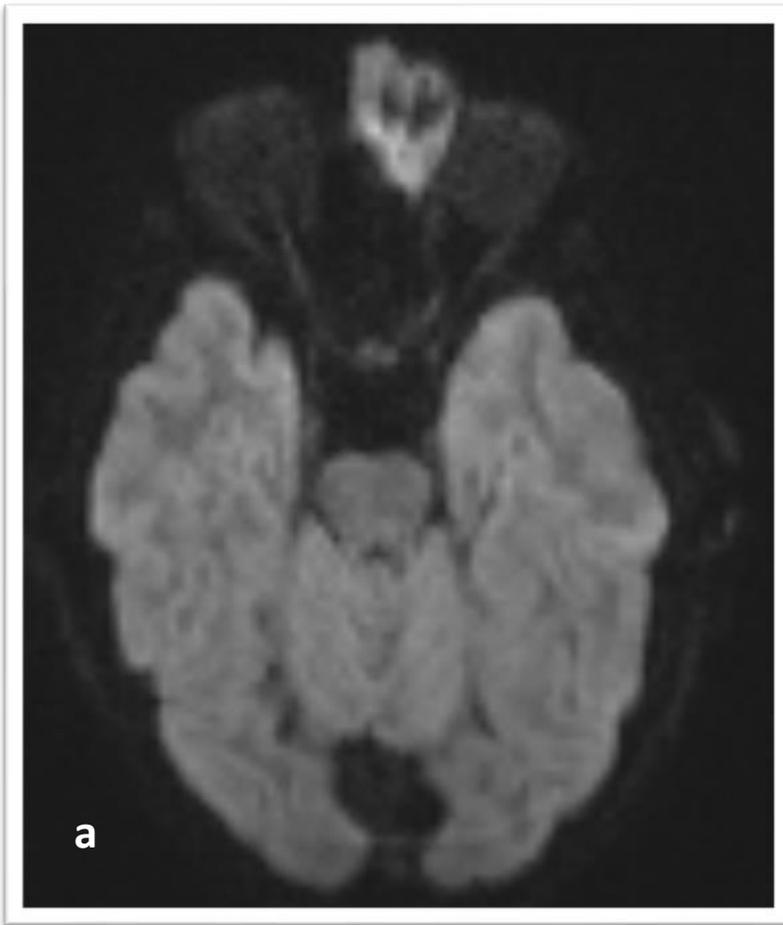

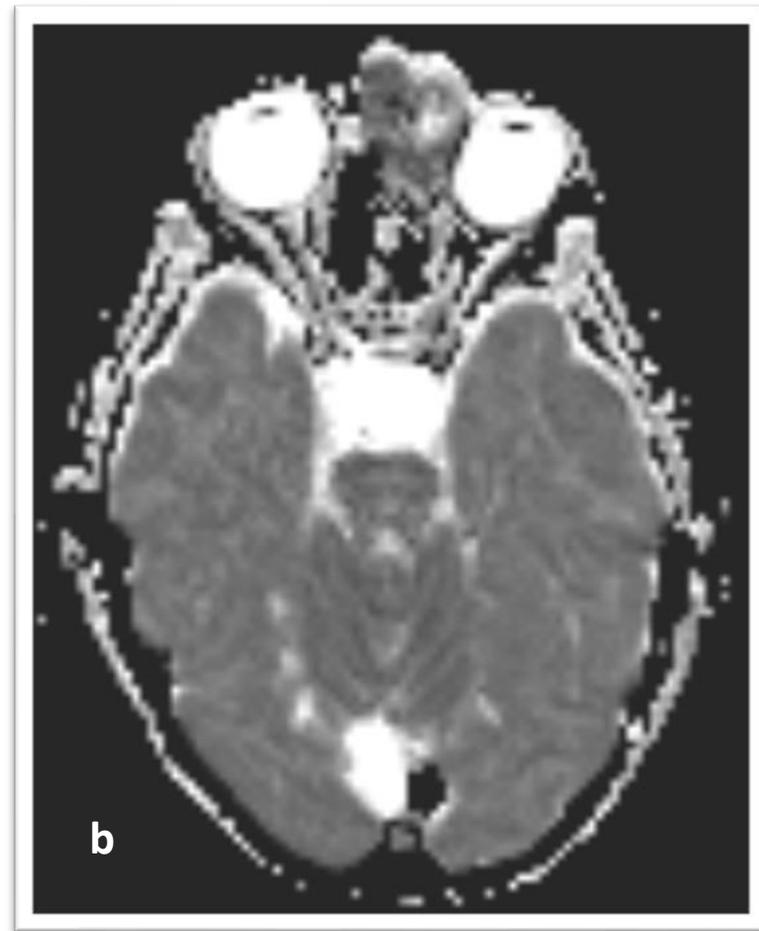

- **Figura 2.**

a e b: DWI com hipersinal e com queda no ADC.



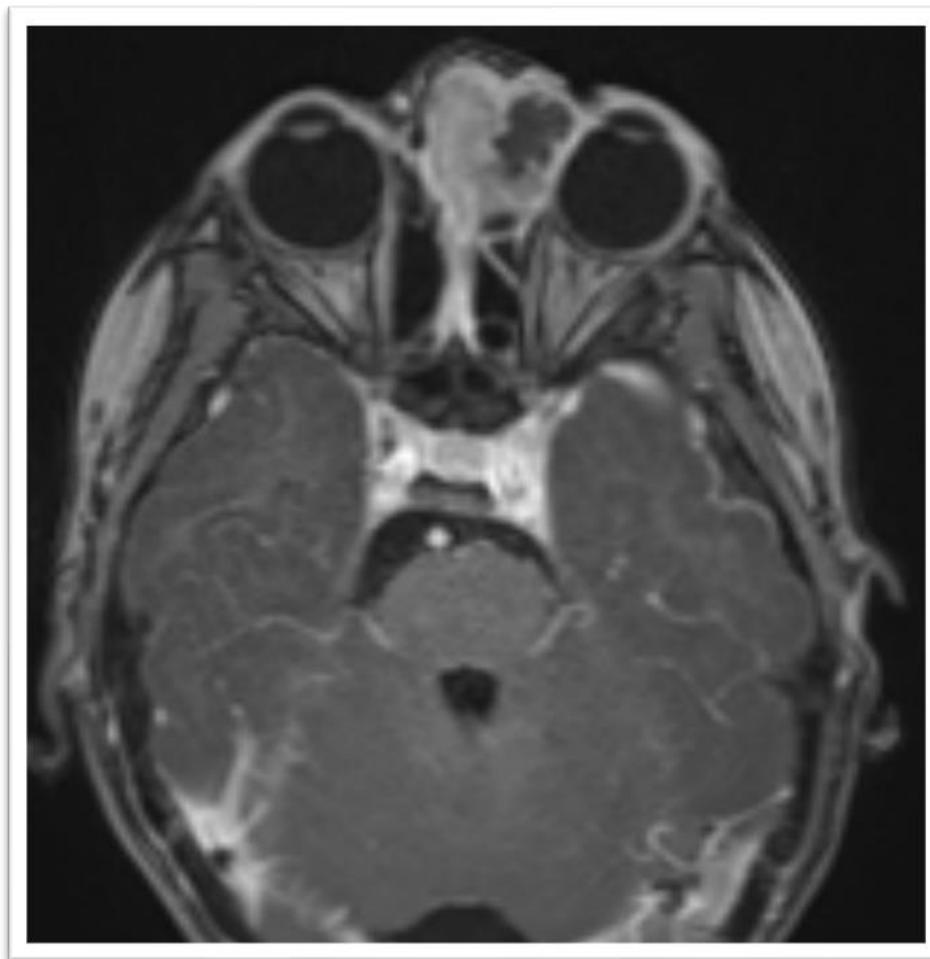

- **Figura 3.**

T1 + Contraste: realce ávido com áreas de baixo realce



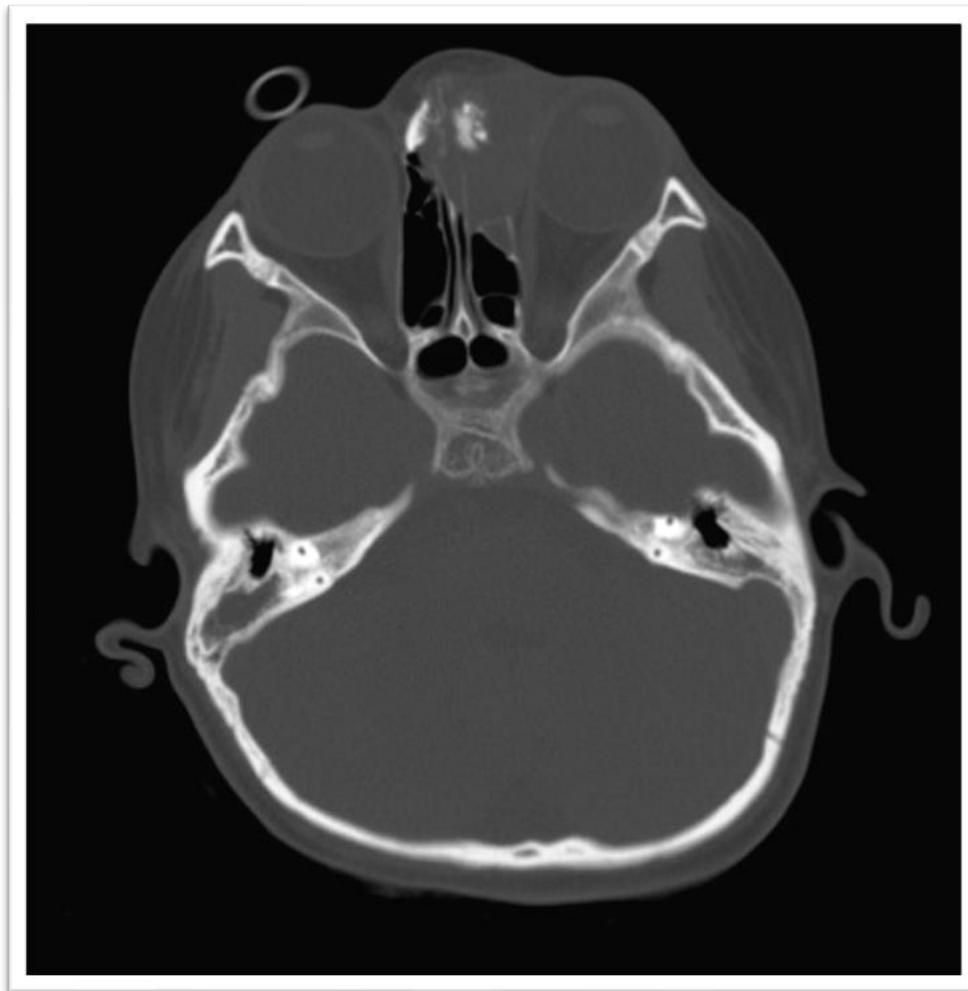

- **Figura 4**

Corte axial de TC demonstrando erosão óssea.