

Figure 1. Axial computed tomography (CT) and contrast enhanced CT (CECT) images at the same level show a polypoid enhancing mass (*) protruding into the ileal lumen (<)

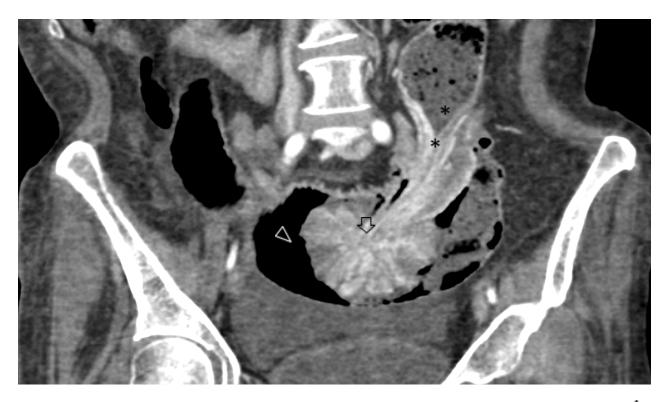

Figure 2. Coronal CECT image shows an enhancing polypoid mass (♣) protruding into the ileal lumen (△) with associated telescoping of the proximal ileal loop (★) giving an appearance of bowel within bowel, consistent with and ileo-ileal intussusception

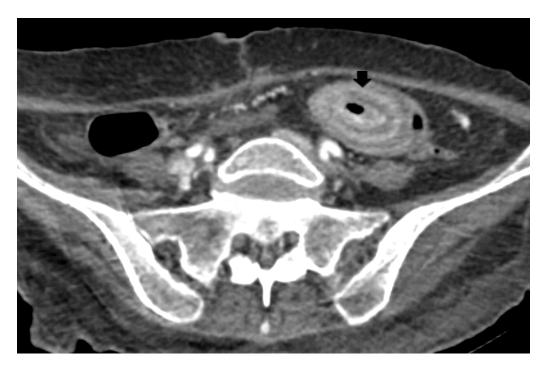

Figure 3. Axial CECT image shows target sign consistent with intestinal intussusception (arrow).

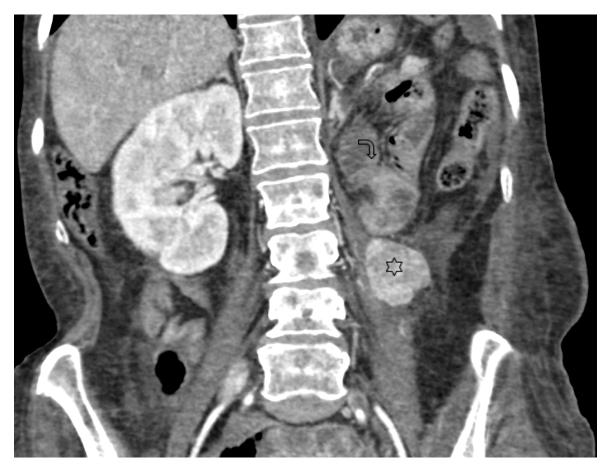

Figure 4. Coronal CECT image reveals an enhancing solid lesion infiltrating the left psoas muscle (\bigcirc). Absence of left kidney is also noted (\bigcirc).